Authors: Márton Márialigeti, Zsolt Becker and Péter Vajdovich
Affiliation: University of Veterinary Medicine, Budapest, Department of Clinical Pathology and Oncology
Address: H-1078, Istvan str. 2. Budapest, Hungary
E-mail: marialigeti.marton@univet.hu, becker.zsolt@univet.hu, vajdovich.peter@univet.hu

Signalment (fig 1)
Species: dog
Breed: hungarian vizsla
Color: golden rust
Age: 8 years
Gender: male

Fig 1

Histrory
Symptoms hed been noted 4 to 5 weeks before the owners brought the dog to our clinic. The referring veterinarian had removed a spike and put the dog on antibiotics. Shortly after the dog vomited and collapsed. The patients blood test results showed anaemia, hyperproteinaemia, hypoalbuminaemia, elevated fructoseamine and urea. Since then the dog was lethargic showing normal appetite and water intake. The dog did not leave Hungary for any other countries.

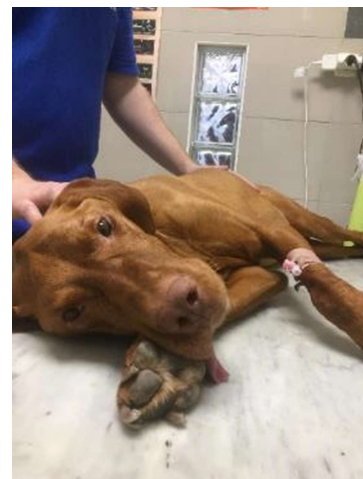

Clinical presentation
The dog was mildly lethargic. Temperature, pulse rate, breathing were within phisiologic limits. Peripheral lymph node examination did not reveal alterations. Abdomnal palpation was unremarkable. A IV/VI murmur was ausculted over the heart. Right front (RF) leg showed lamenes was observed along with hyperkeratotic foot pads on all four limbs and a painful RF foot pad.

Hematology (analyzer: Sysmex XT 2000i, fig 2: histograms)

RBC	3,18 x 10^{12}	(5,12 – 7,90)
Ht	20,2 %	(35,0 – 52,0)
Hb	68 g/L	(120 – 190)
MCV	63,5 fL	(62,0 – 60,0)
MCH	21,4 pg	(22,0 – 26,0)
MCHC	337 g/L	(305 – 355)
RDW-CV	22,6 %	(12,9 – 18,2)
Platelet	138 x 10^{9}	(110 – 600)
PCT	0,13 %	(0,14 – 0,50)
MPV	9,5 fL	(9,0 – 14,0)
PDW	11,6 fL	(10,0 – 20,0)
P-LCR	22,2 %	(16,0 – 50,0)
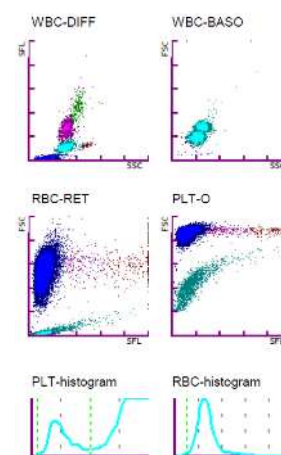

WBC	6,50 x 10^{9}	(5,60 – 14,50)
Neut%	66,6 %	(40,0 – 75,0)
Lymph%	26,0 %	(10,0 – 27,0)
Mono%	5,8 %	(2,0 – 12,0)
Eo%	1,4 %	(2,0 – 12,0)
Baso%	0,2 %	(0,0 – 0,1)
Atyp%	0,3 %	
Retic %	1,51 %	(0,15 – 1,50)

Fig 2

Absolute counts

Neut#	4,33 x 10^9/L	(3,00 – 9,50)
Lymph#	1,69 x 10^9/L	(1,50 – 5,00)
Mono#	0,36 x 10^9/L	(0,10 – 10,40)
Eo#	0,09 x 10^9/L	(0,20 – 1,80)
Baso#	0,01 x 10^9	(0,00 – 0,10)
Atyp#	0,02 x 10^9	
Retic#	48,0 * 10^9	(20,0 – 150,0)

Blood smear examination
Blood smear examination correlated well with the automated cell count. Acanthocytosis was found and several microfilariae were observed without centrifugation.

Findings
Normocytic, mildly hypochromic non-regenerative anaemia, microfilaraemia.

Biochemistry (analyzer: Beckmann-Coulter AU480)

Alb	4,4 g/L	(25 – 45)
TP	144,3 g/L	(55 – 75)
ALT	61 U/L	(< 60)
AP	72 U/L	(30 – 280)
Amy	771 U/L	(< 900)
Urea	8,6 mmol/l	(4,0 – 9,0)
Creatinine	124 µmol/l	(40 – 140)
Phosphate	1,6 mmol/l	(0,8 – 1,8)
TotCalcium	2,50 mmol/l	(2,0 – 3,0)
Ca^{2+}	1,43 mmol/l	(0,50 – 1,50)
K^{+}	5,03 mmol/l	(3,5 – 5,5)
Na^{+}	140,7	(135-155)
LDH	41 U/L	(<200)

Fig 3

Hemolytic, icteric and lipaemic indices were normal.

Findings
A markedly elevated total protein (TP) and decreased albumin (Alb) was seen. Albumin assay was performed manually on the serum sample as well as on a control sera to inspect for sample turbidity changes (fig 3). There was no turbidity observed.

Serum protein electrophoresis, agarose gel (IDEXX Gmbh, Ludwigsburg, fig 4)

Serum electrophoresis (agarose gel)				
Total protein	**155**	+	54 - 76	g/l
A/G	**0.3**	-	> 0.8	
Albumin (%)	**21.0**	-	44.5 - 62.2	%
alpha-1 globulin (%)	**3.0**		2.3 - 4.2	%
alpha-2 globulin (%)	**3.5**	-	11.4 - 19.0	%
beta-1 globulin (%)	**10.8**	+	3.2 - 8.9	%
beta-2 globulin (%)	**2.8**	-	9.8 - 18.7	%
gamma globulin (%)	**58.9**	+	5.7 - 17.0	%
Albumin (abs.)	**32.6**		24.0 - 47.0	g/l
alpha-1 globulin (abs.)	**4.7**	+	1.3 - 2.8	g/l
alpha-2 globulin (abs.)	**5.4**	-	6.0 - 13.0	g/l
beta-1 globulin (abs.)	**16.8**	+	1.8 - 6.6	g/l
beta-2 globulin (abs.)	**4.3**	-	5.1 - 13.0	g/l
gamma globulin (abs.)	**91.4**	+	3.5 - 9.4	g/l
Leishmania infantum antibodies (ELISA)	**0.1**		< 7.0	TU

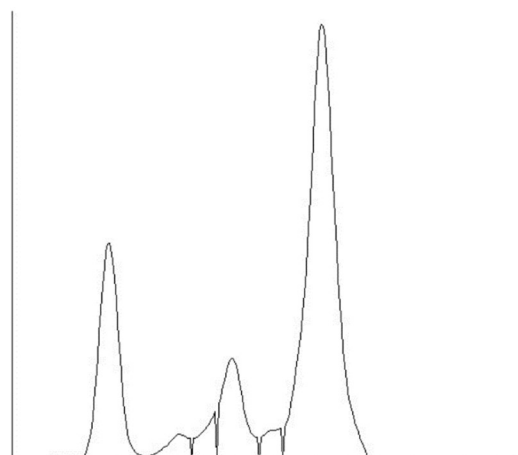

Fig 4

Findings
Serum protein electrophoresis shows a marked elevation of TP. Hypergammaglobulinaemia along with elevated beta-1 globulin levels are readily visible. Absolute values of the other globulin fractions

are decreased. Contrary to the extremely low albumin levels measured by our biochemistry system the electrophoresis indicates albumin levels within the referene interval.

Serology
Negative IDEXX SNAP Heartworm RT
Leishmania infantum ELISA test: 0,1 TU (<7 TU considered negative)

Urine examination
TP (ultrasensitive): 2,25 g/l
Crea: 4425 umol/l
TP/Crea: 4,5

Findings
Elevated TP (ultrasensitive)/creatinine ratio.

Ultrasound

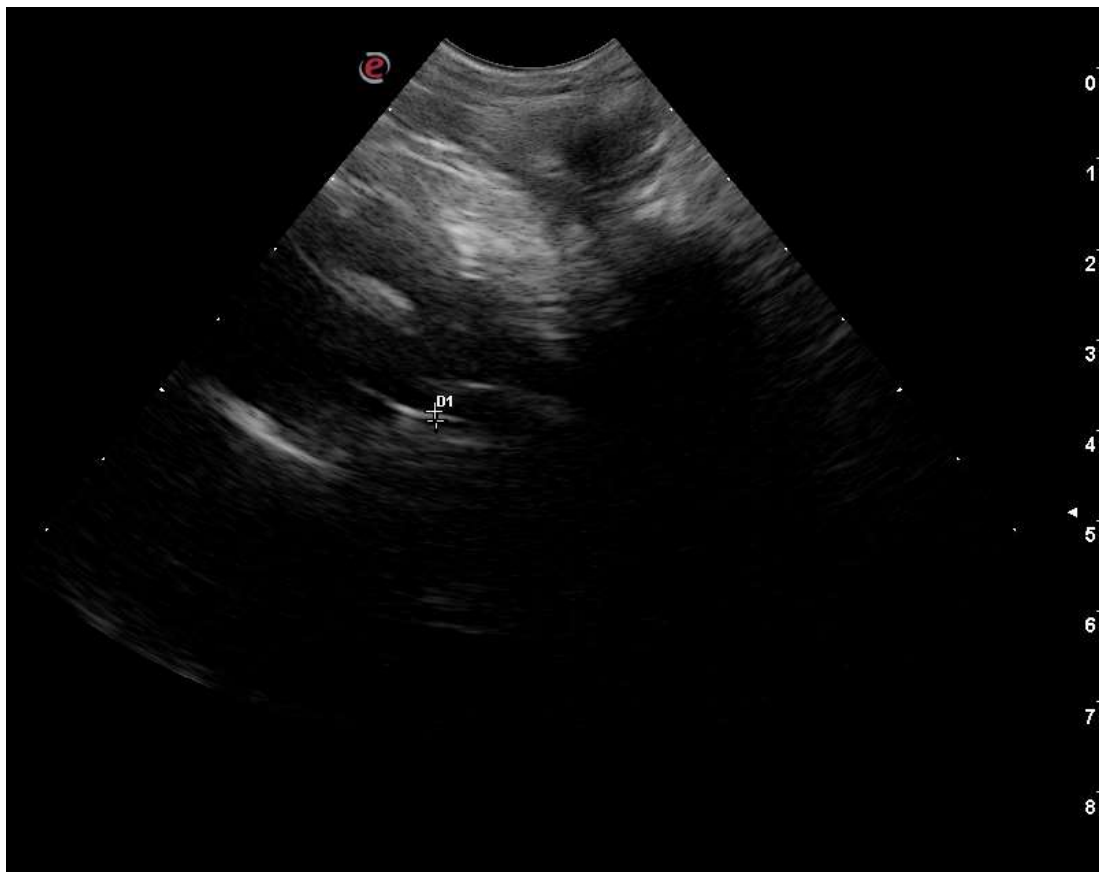

Fig 5

Findings
A hyperechoic shadow appears in the pulmonary artery consistent with D. immitis infection (fig 5). Abdominal scan revealed hepatomegaly and splenomegaly. Renal corticomedullary echogenicity was increased on both sides.

X-ray:

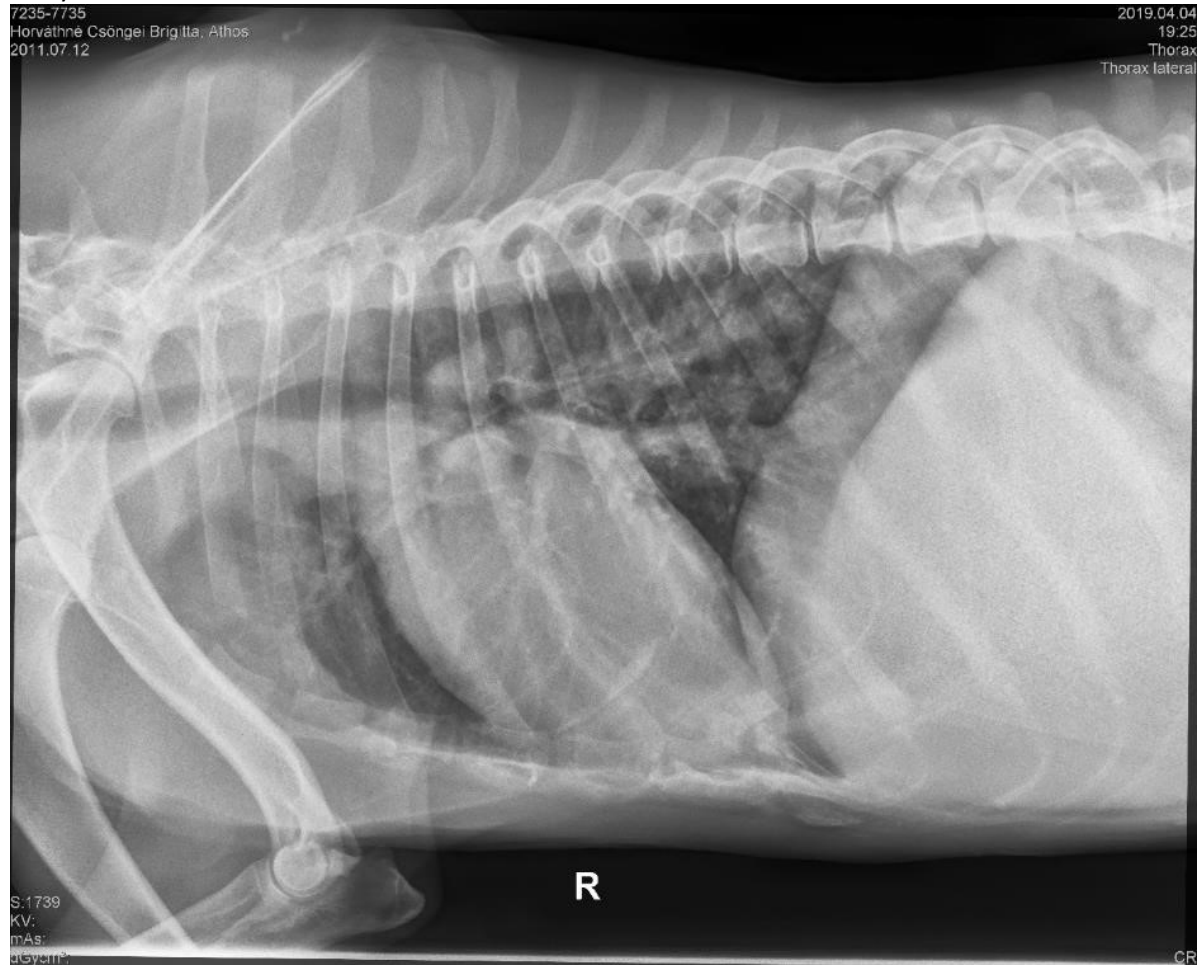

Fig 6

Findings

Right lateral (fig 6), left lateral and ventrodorsal projections were obtained. Osseous pathology has not been observed. Dilatation of the pulmonary veins is be seen. Lytic lesions were not observed.

PCR

Positive for both D. immitis and D. repens.

Doxycyclin, prednisolone and clopidogrel were prescribed for the patient. At the time of the initial presentation anasthesia was considered risky. After a month of treatment the patients condition improved considerably. FNA samples from the liver and spleen were obtained as well as bone marrow for smear examination.

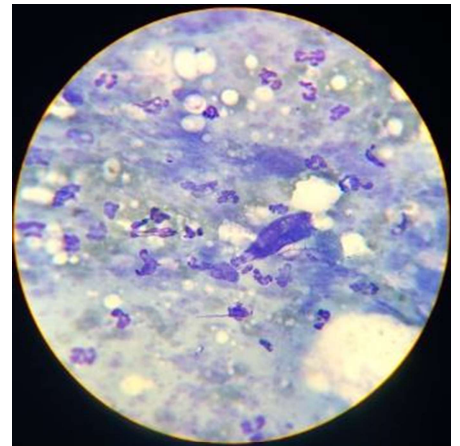

FNA and bone marrow aspirate

Bone marrow (fig 7 and 8)

Basophilic metamyelocyte	0	0.00%
Band neutrophil	22	15.94%
Band eosinophil	0	0.00%
Band basophil	0	0.00%
Segmented neutrophil	69	50.00%
Segmented eosinophil	0	0.00%
Segmented basophil	0	0.00%
ERYTHROID SERIES	23	16.67%
Proerythroblast	1	0.72%
Basophilic erythroblast	4	2.90%
Polychromatophilic erythroblast	1	0.72%
Orthochromic erythroblast	17	12.32%
LYMPHOPLASMACYTIC SERIES	11	7.97%
Lymphoblast	0	0.00%
Prolymphocyte	1	0.72%
Lymphocyte	8	5.80%
Plasma cells	2	1.45%
MONOCYTIC SERIES	6	4.35%
Monoblast	0	0.00%
Promonocyte	2	1.45%
Monocyte	4	2.90%
OTHER	0	0.00%
Mast cells	0	0.00%
Other cells	0	0.00%
MITOTIC FIGURES		
Myeloid cell mitosis	0	---
Erythroid cell mitosis	0	---

The predominant cell types are the segmented neutrophhil granulocytes. Monocytes and promonocytes as well as myelocytes were seen, but no promyelocytes or myeloblasts. Some erythropoietic precursor cells were also seen. Many of them were denudated, or showed a very thin cytoplasm. There was a cytoplasmic shirnkage.

Spleen FNA smear (fig 9 and 10):
The splenic sample contained large numbers of plasma cells (51 %) along with splenic stromal cells (33 %) and a small portion of lymphocytes (8,8 %), segmented neutrophils (5,1 %) and monocytes (2,1 %).

Liver FNA smear:
The sample obtained from the liver was very much acellular. It contained some damaged, atypical liver cells with cytoplasmic shrinkage. Occasionally plasma cell and macrophages were also seen.

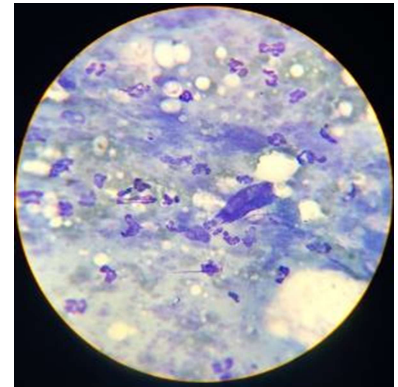

Fig 7

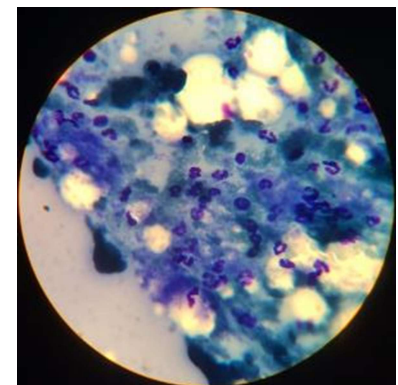

Fig 8

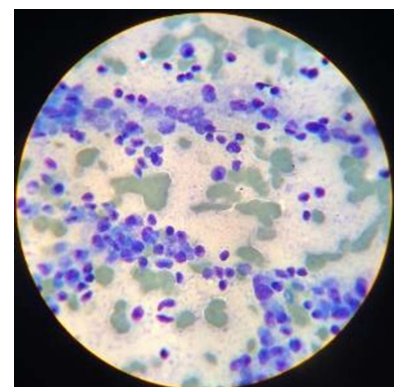

Fig 9

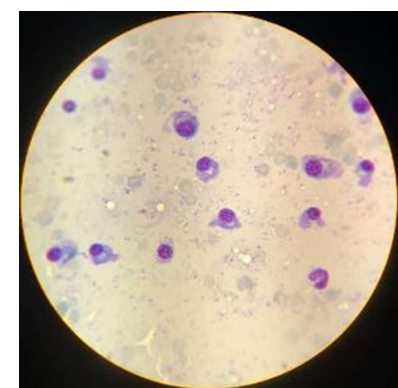

Fig 10